

# Representative Venograms

Endovascular

| Pig # | Location         | Treatment | Ultrasound   |
|-------|------------------|-----------|--------------|
| 16    | Right Iliac Vein | MVT-101   | Endovascular |

Pre Treatment



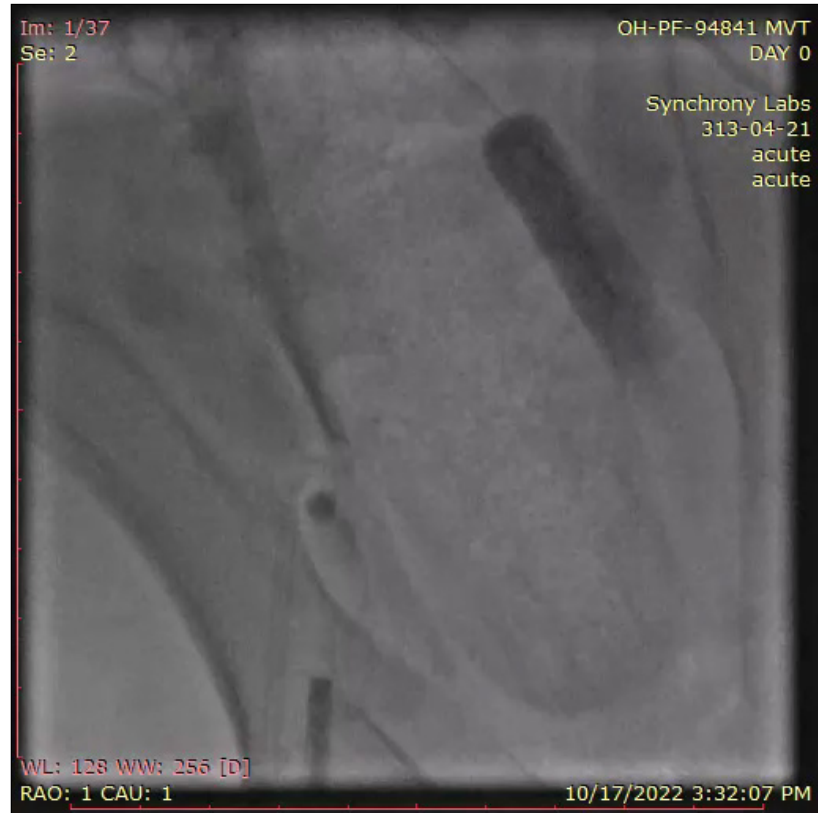

Post Treatment

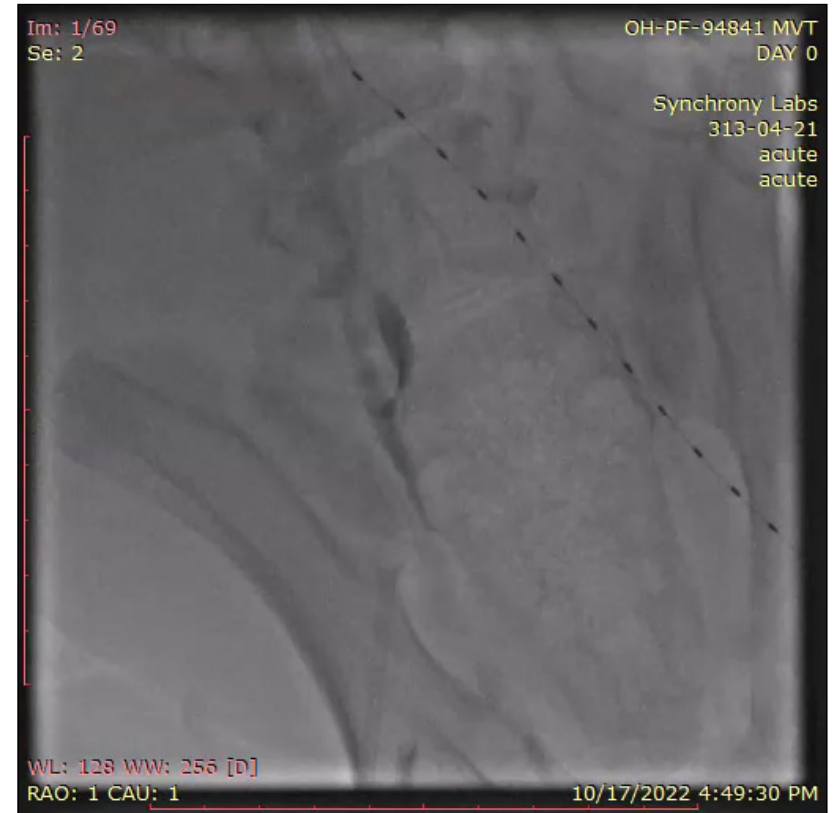

| Pig # | Location         | Treatment       | Ultrasound   |
|-------|------------------|-----------------|--------------|
| 22    | Right Iliac Vein | MVT-101 and tPA | Endovascular |

Pre Treatment



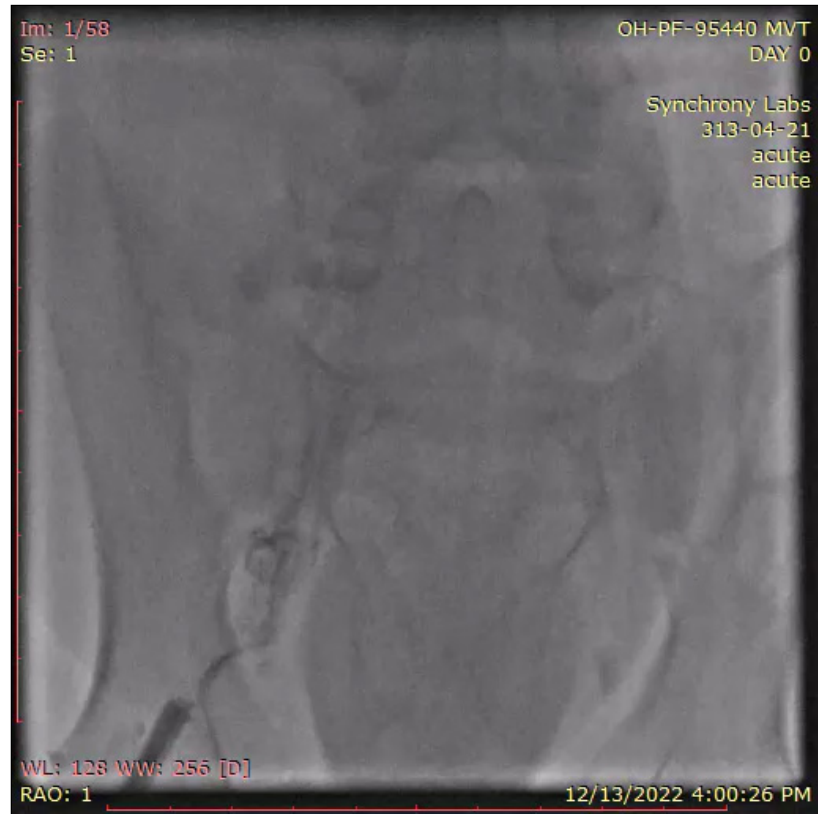

Post Treatment

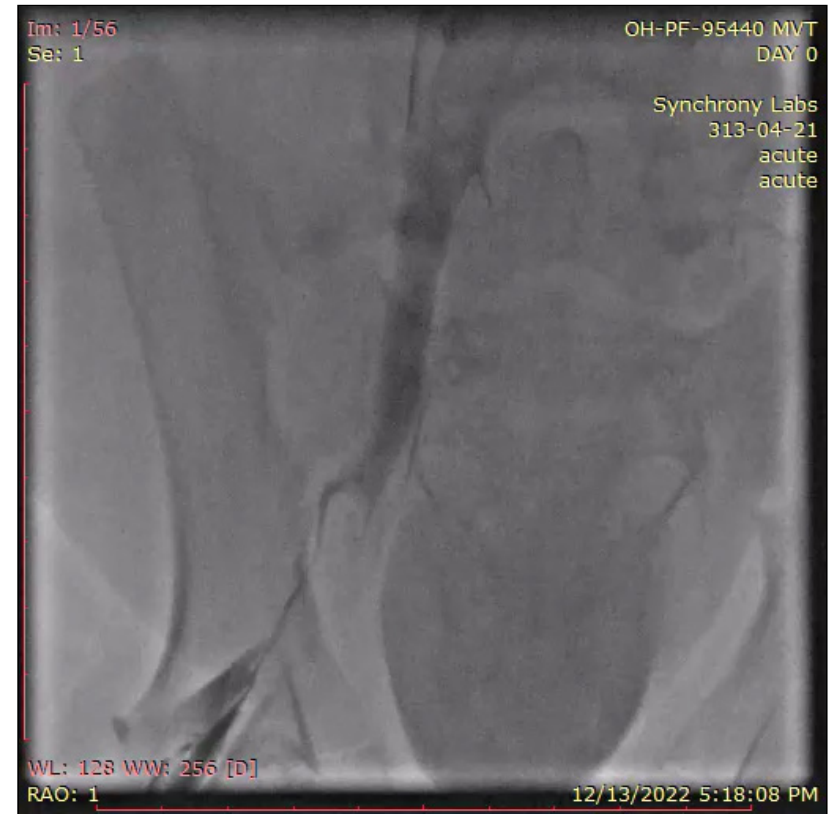

| Pig # | Location        | Treatment | Ultrasound   |
|-------|-----------------|-----------|--------------|
| 24    | Left Iliac Vein | tPA       | Endovascular |

Pre Treatment



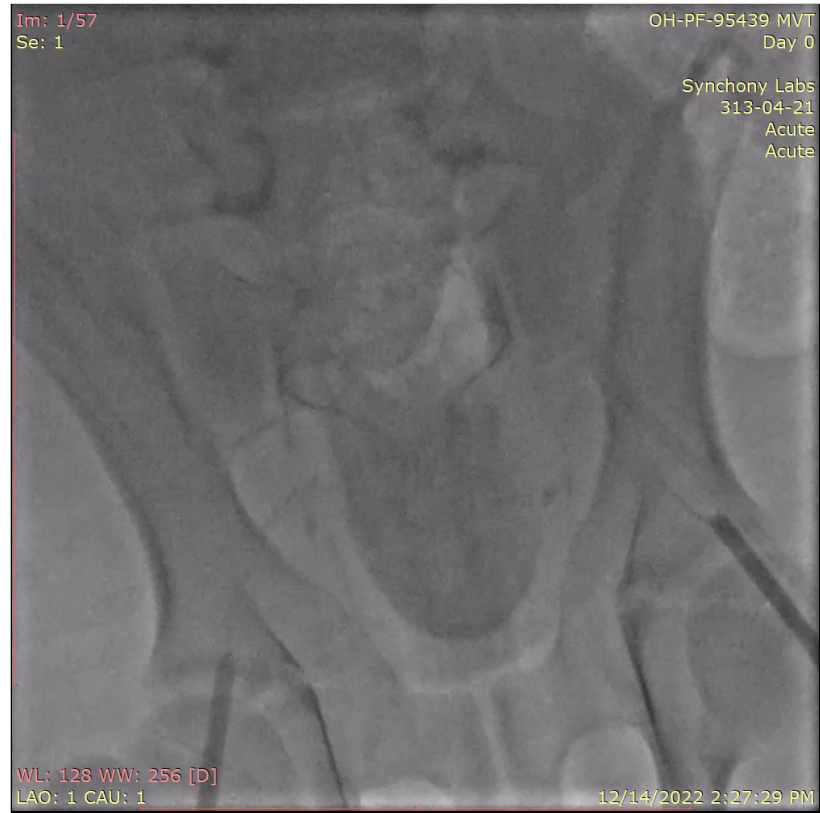

Post Treatment

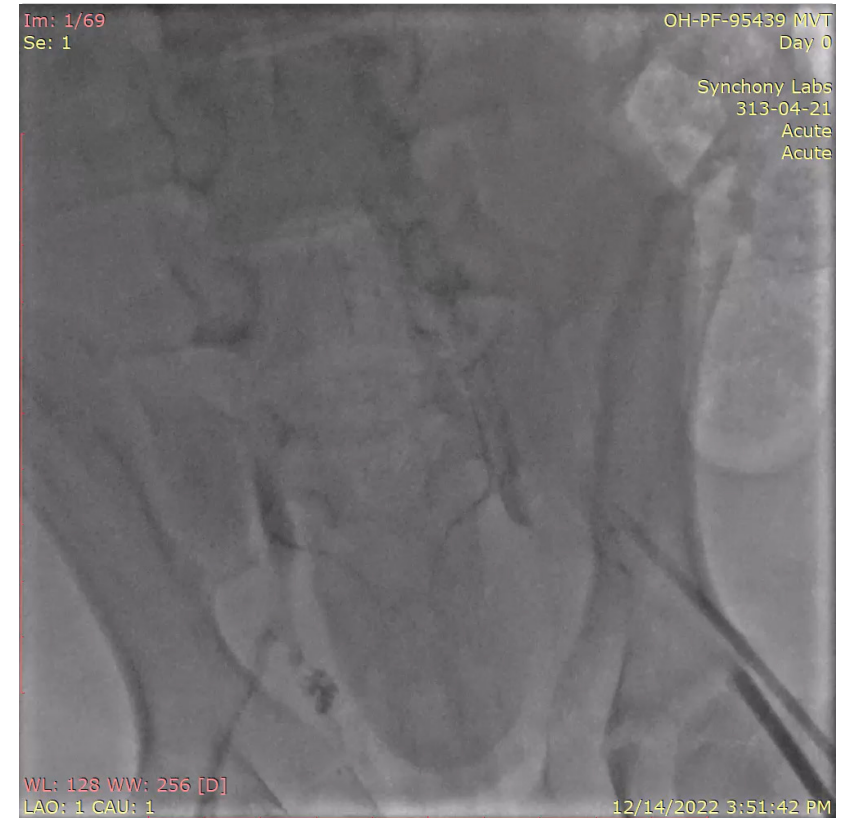

| Pig # | Location        | Treatment    | Ultrasound   |
|-------|-----------------|--------------|--------------|
| 16    | Left Iliac Vein | No Treatment | Endovascular |

Pre Treatment



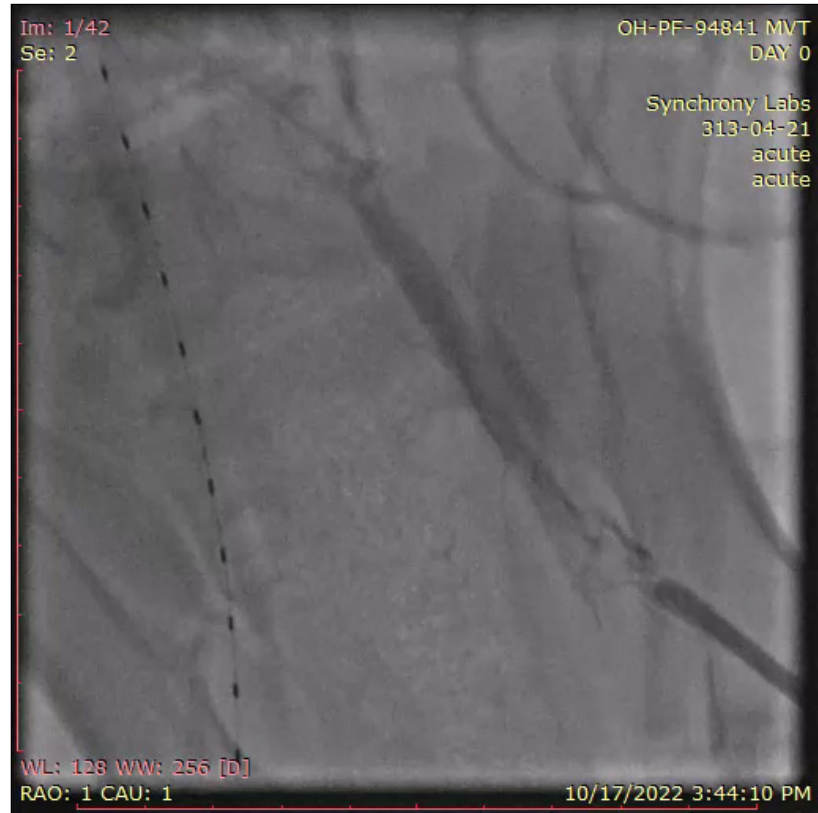

Post Treatment



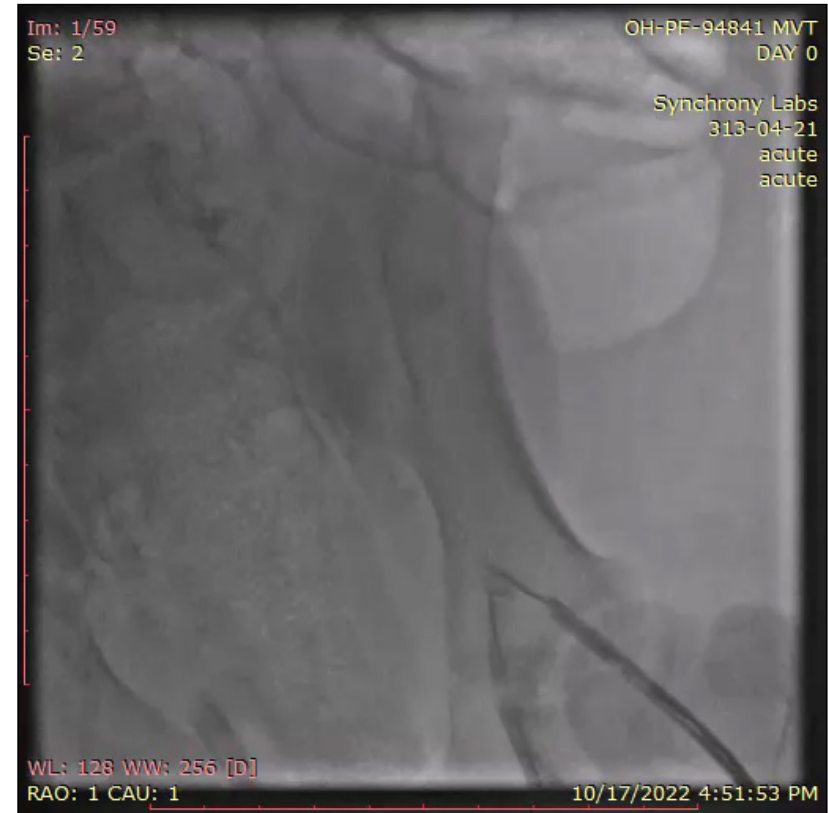

Transcutaneous

| Pig # | Location        | Treatment        | Ultrasound     |
|-------|-----------------|------------------|----------------|
| 13    | Left Iliac Vein | MVT-101 with tPA | Transcutaneous |

Pre Treatment

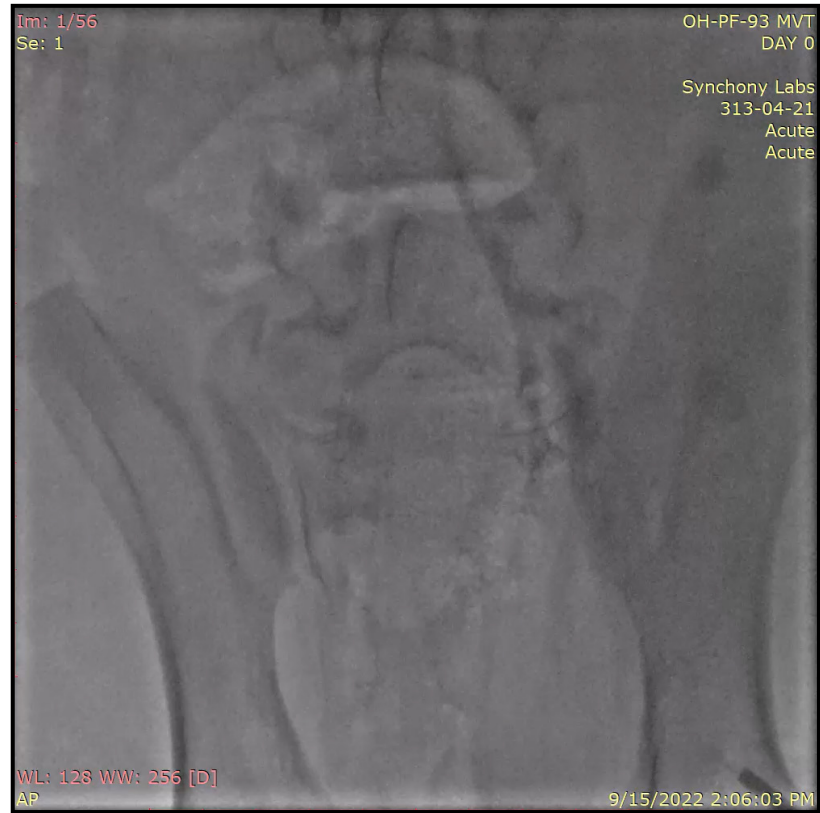

Post Treatment



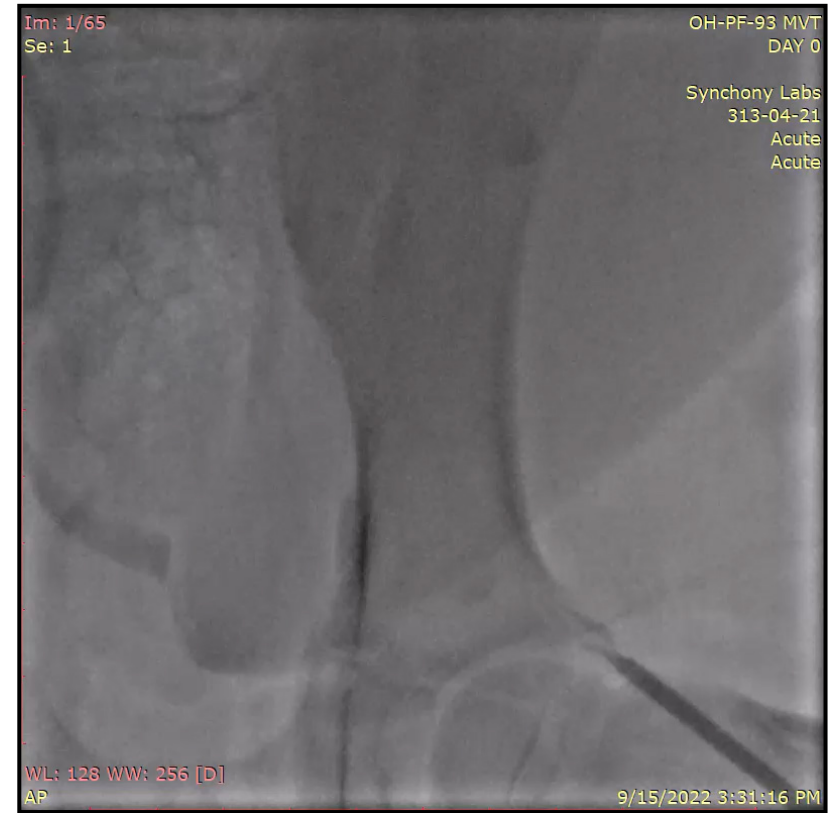

| Pig # | Location         | Treatment | Ultrasound     |
|-------|------------------|-----------|----------------|
| 29    | Right Iliac Vein | tPA       | Transcutaneous |

Pre Treatment

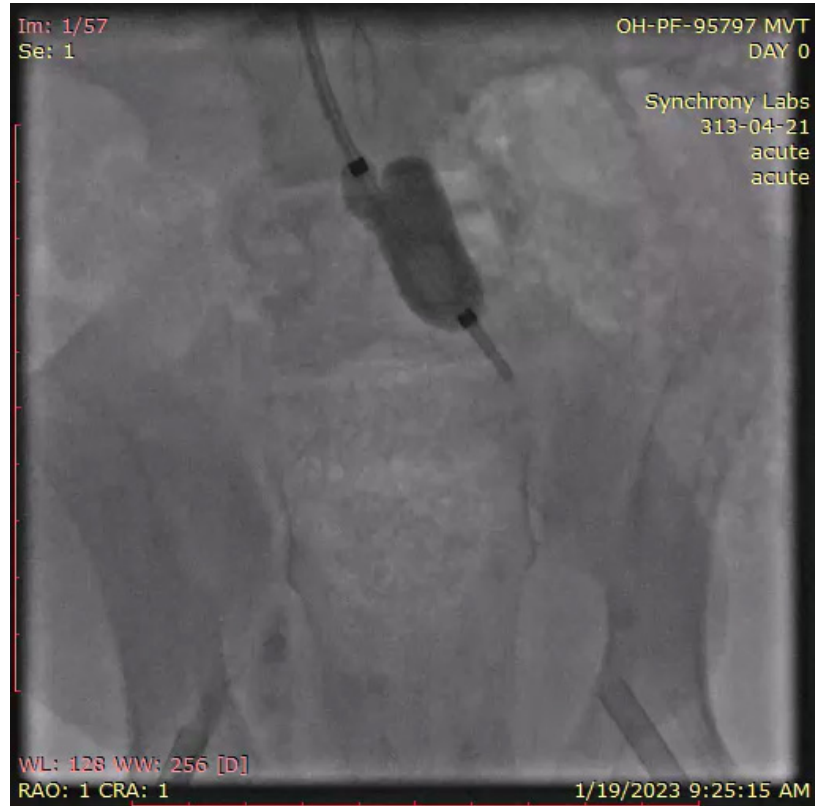

Post Treatment



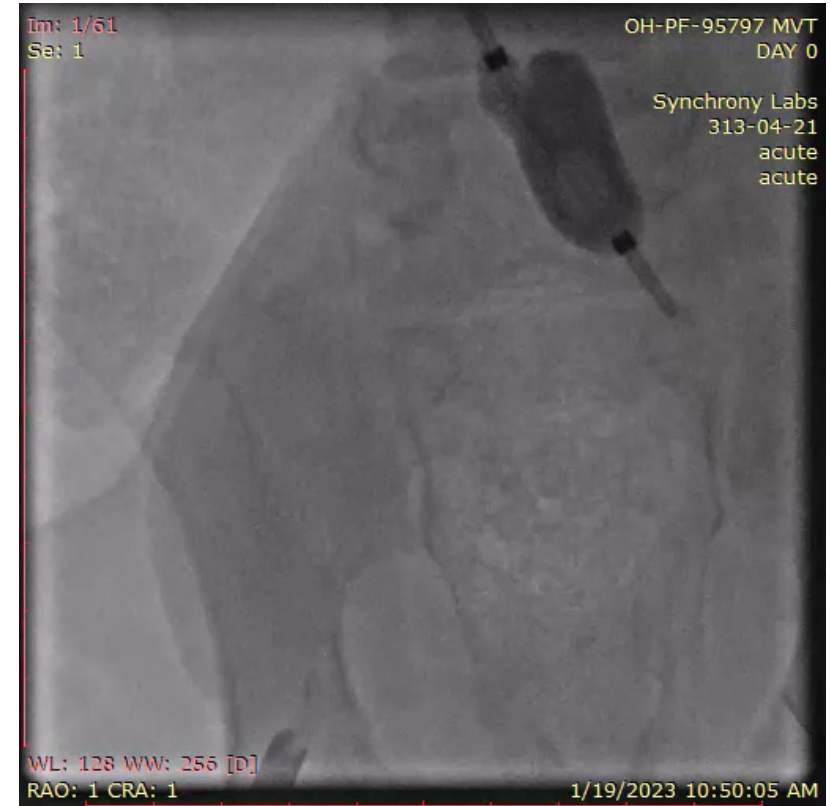

| Pig # | Location         | Treatment    | Ultrasound     |
|-------|------------------|--------------|----------------|
| 14    | Right Iliac Vein | No Treatment | Transcutaneous |

Pre Treatment



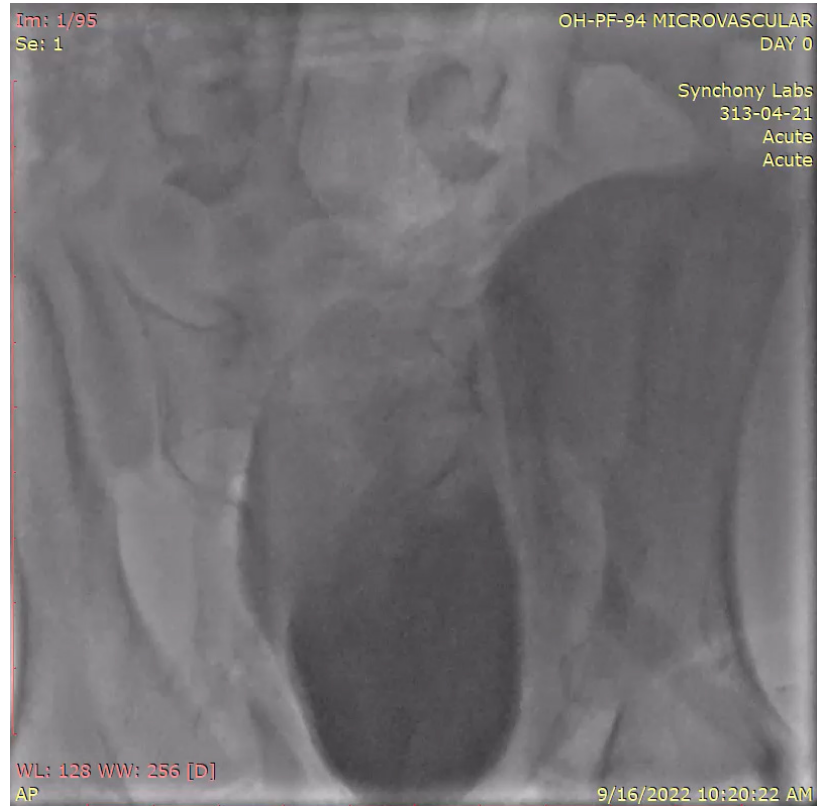

Post Treatment

